

CARDIOVISE DEC REPORT

09/18/01 17:21
Vent rate: 40 BPM
PR int: 178 ms
QRS dur: 78 ms
QT/QTc: 394/323 ms
P-QRS-T axes: 49 50 49
Reviewed by:

- 101
- ABNORMAL ECG.
 - NORMAL SINUS RHYTHM
 - MEDIUM ANTERIOR NON-ACUTE INFARCT
 - STRONG EVIDENCE OF LEFT VENTRICULAR HYPERTROPHY
 - S3, S4 DETECTED

UNCONFIRMED REPORT



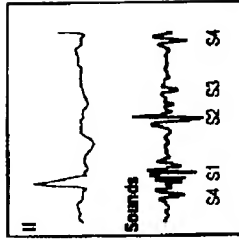

102

Evidence of LVR
Minimal Moderate Strong



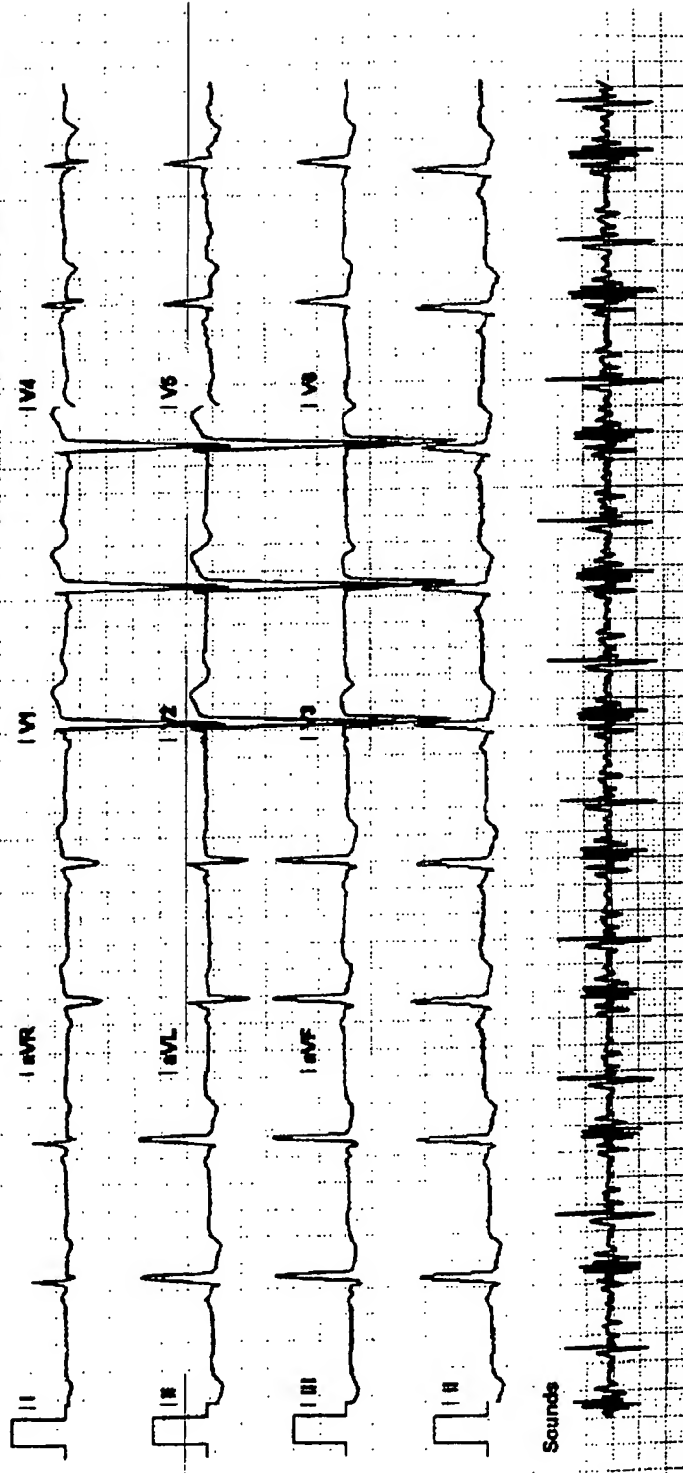

150Hz 0.03 408.87 CV 3.125

FIG. 1

The ECG (electrical activity)



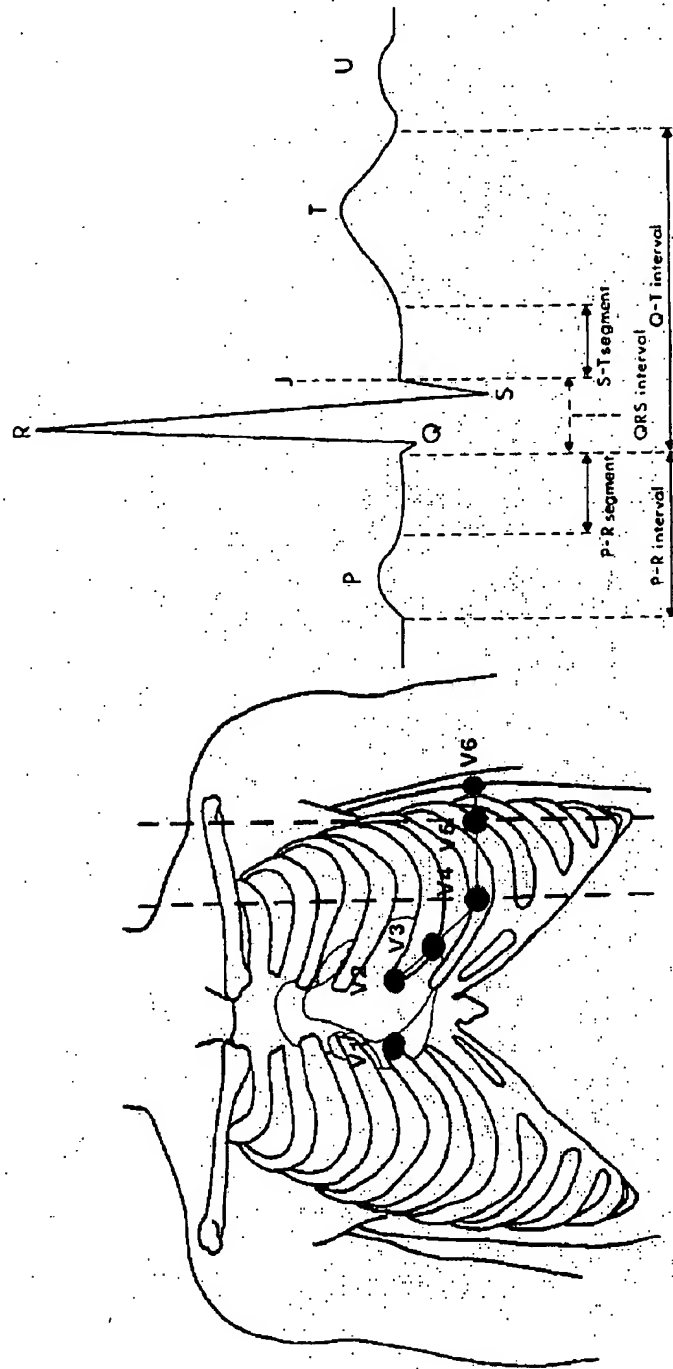

Inovise Medical, Inc.

BSP 04/23/02

FIG. 2

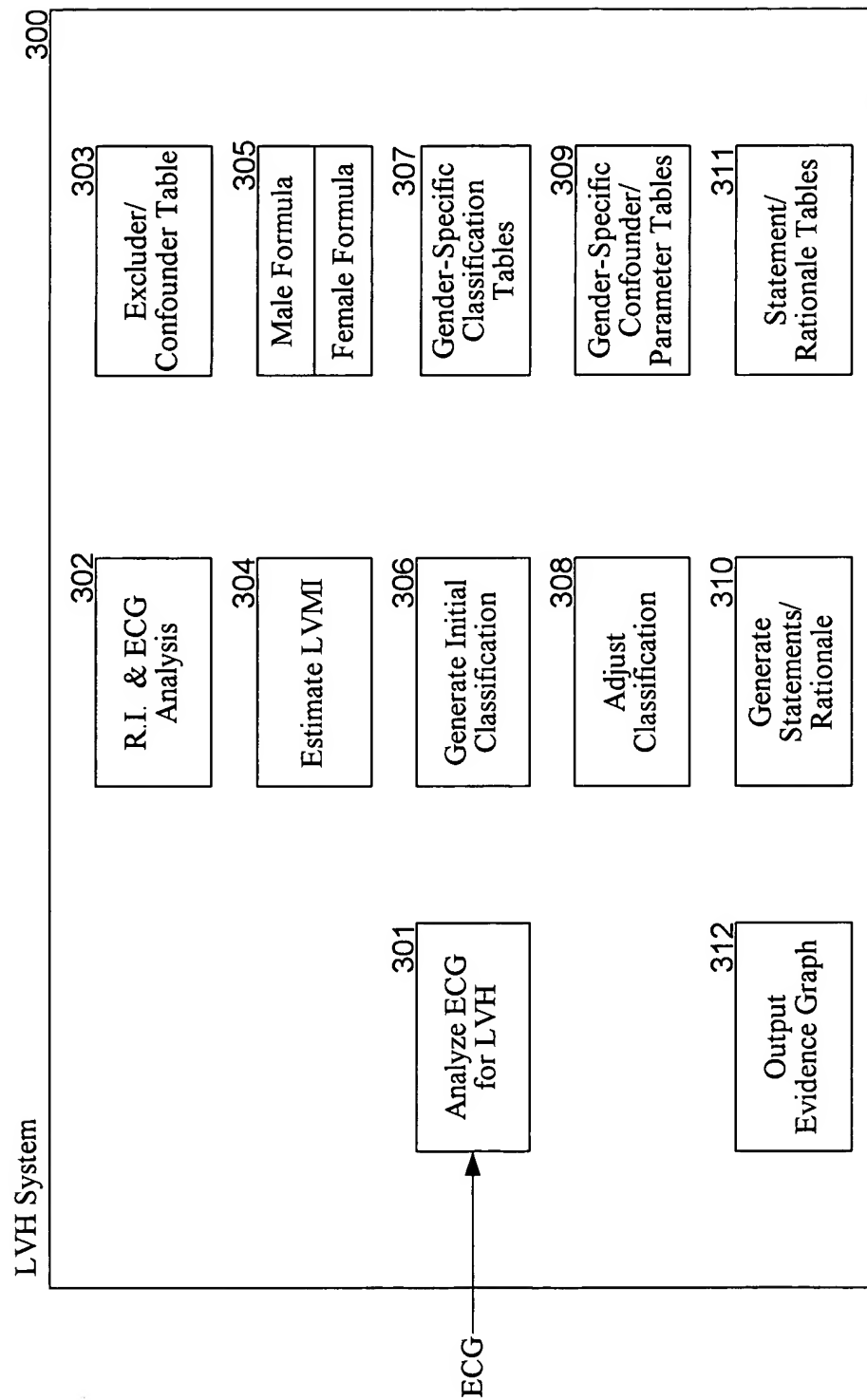

FIG. 3

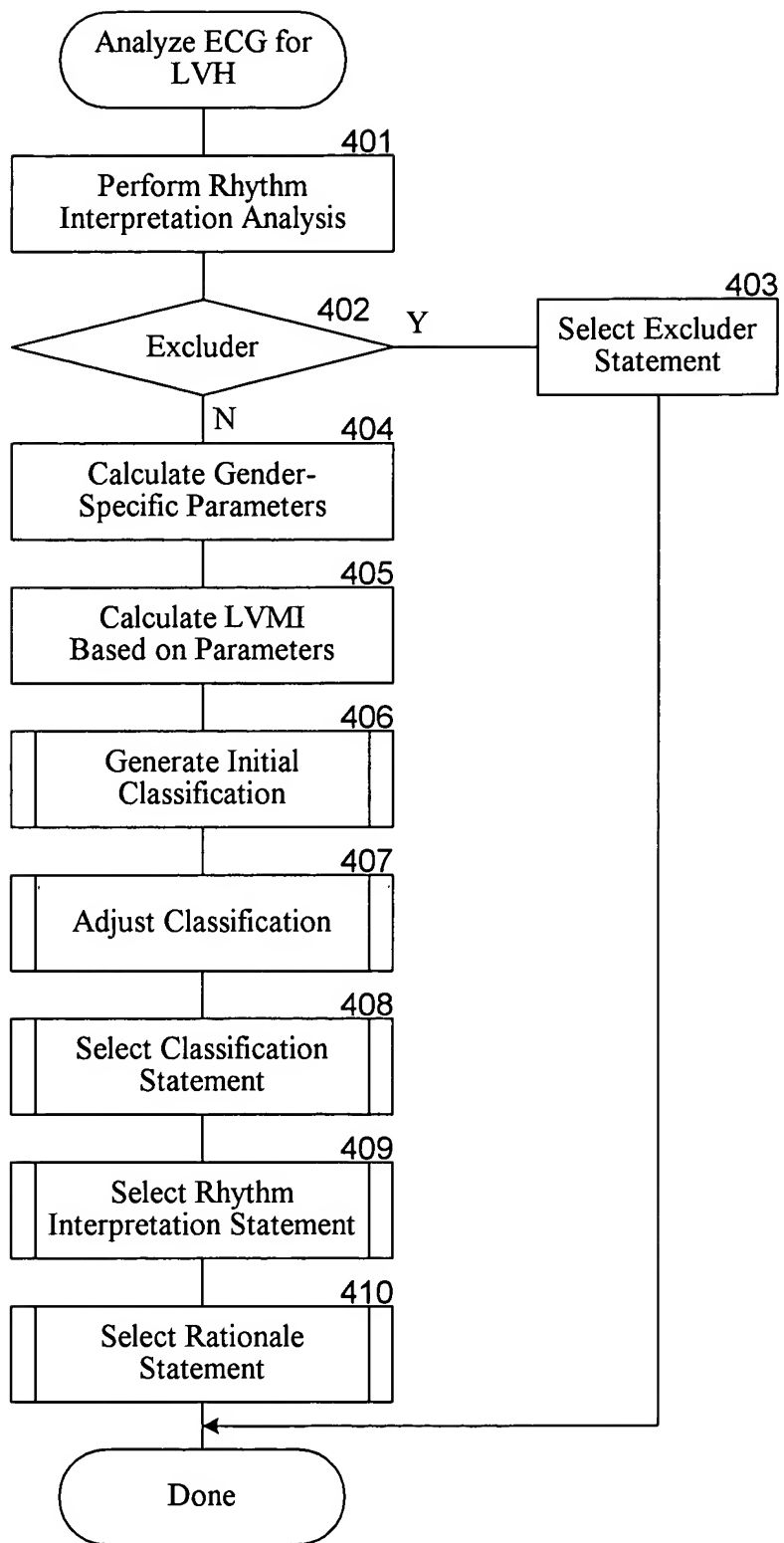

FIG. 4

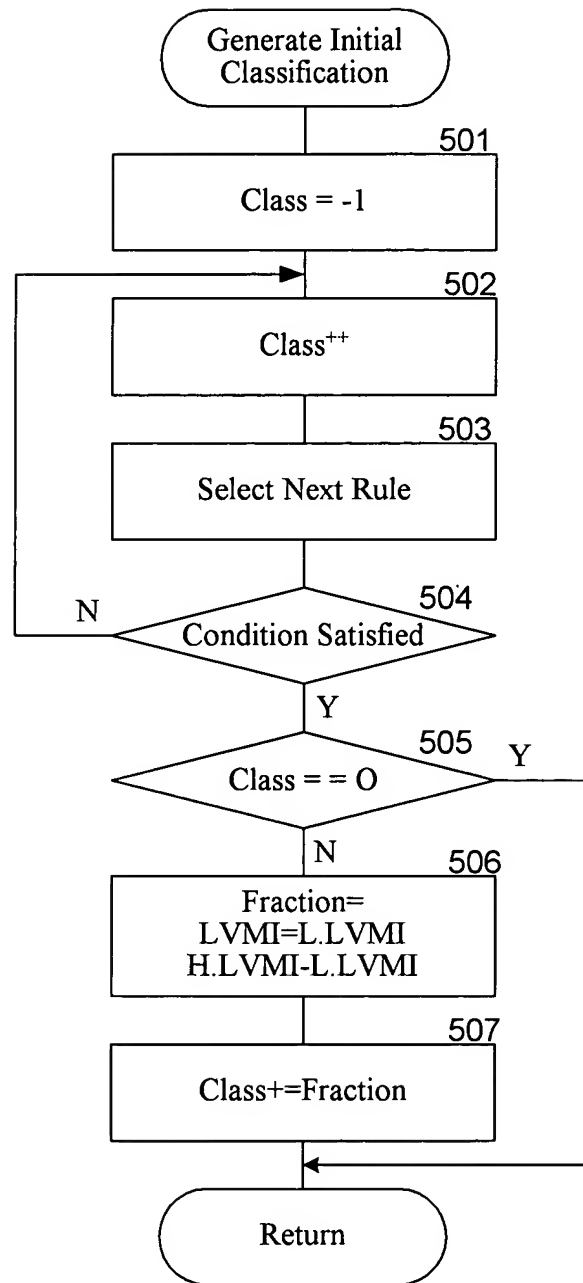

FIG. 5

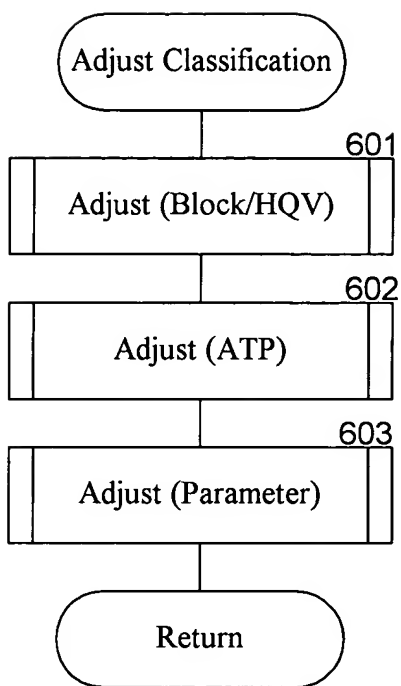

FIG. 6

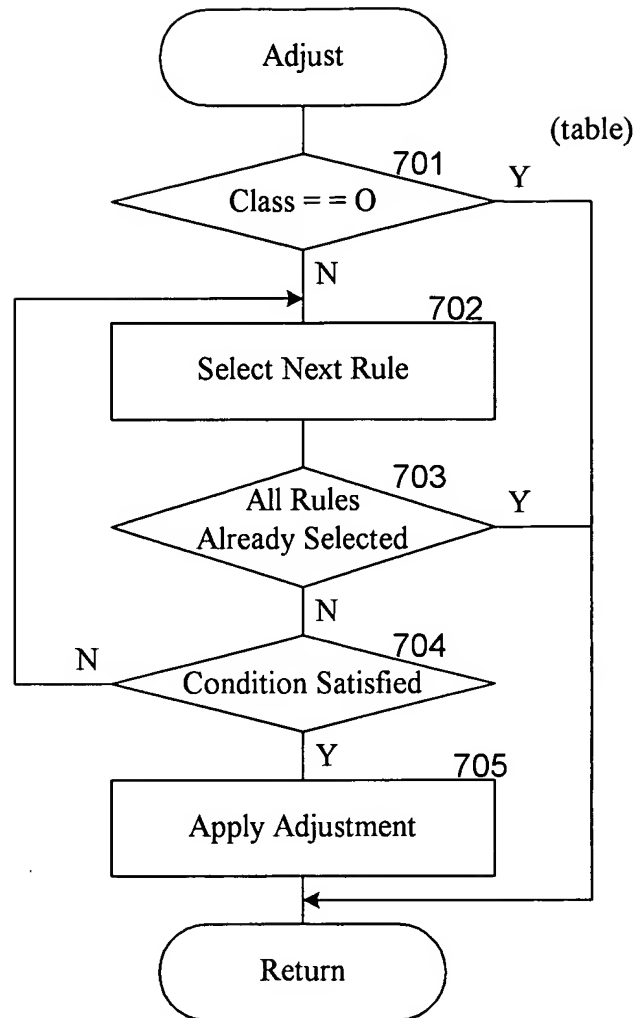

FIG. 7

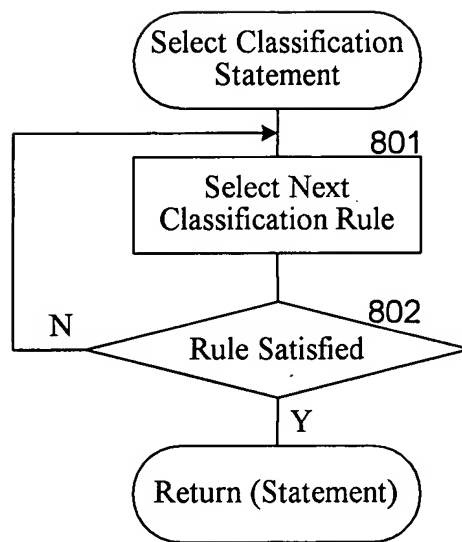

FIG. 8

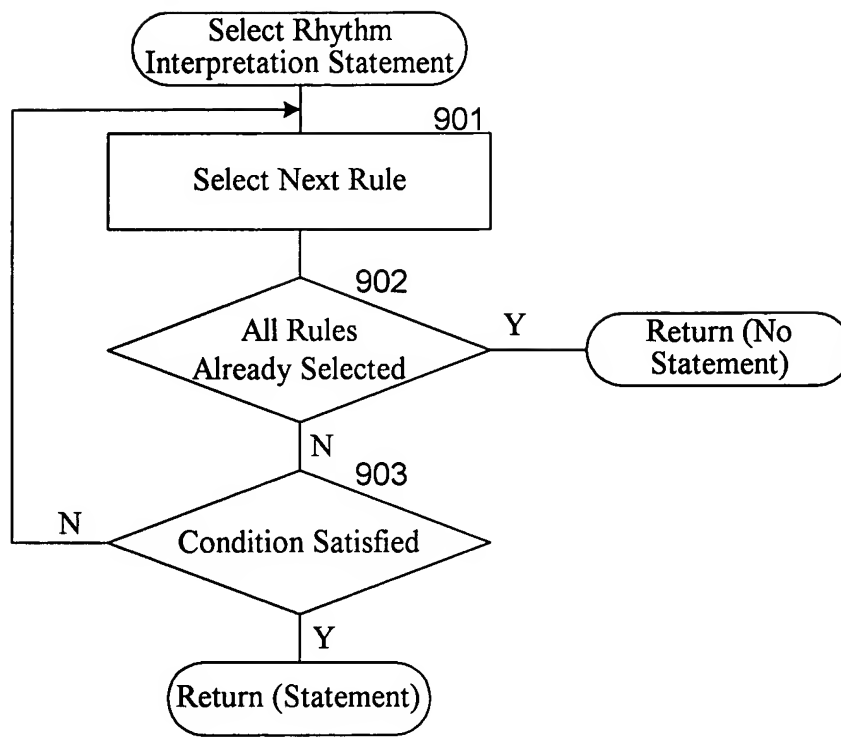

FIG. 9

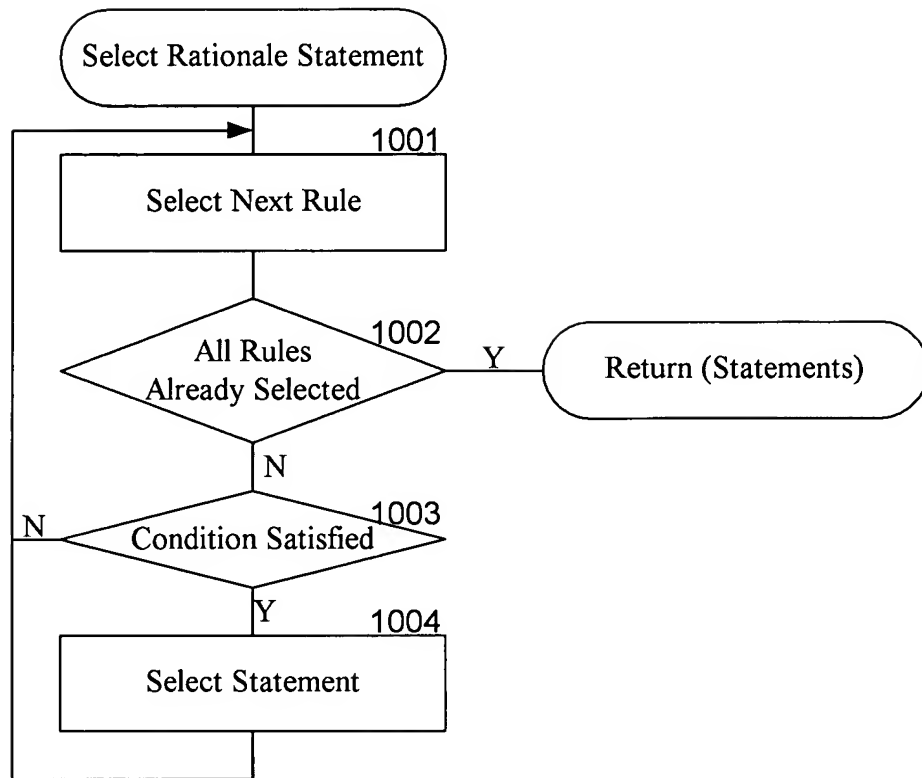

FIG. 10

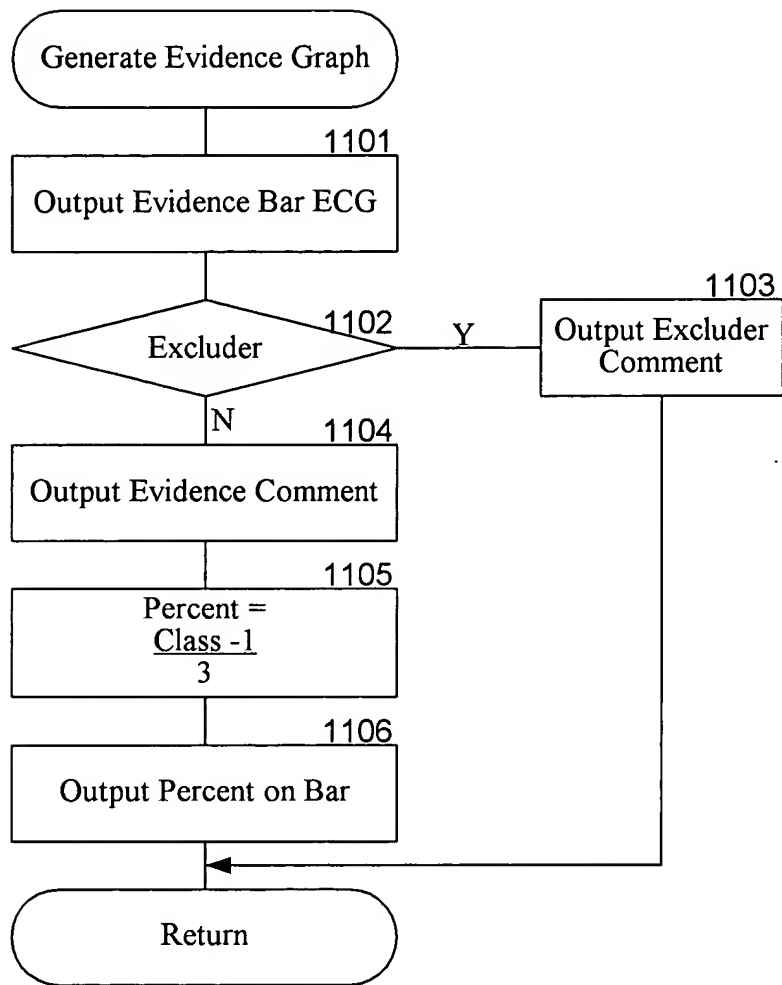

FIG. 11